

Fig.2

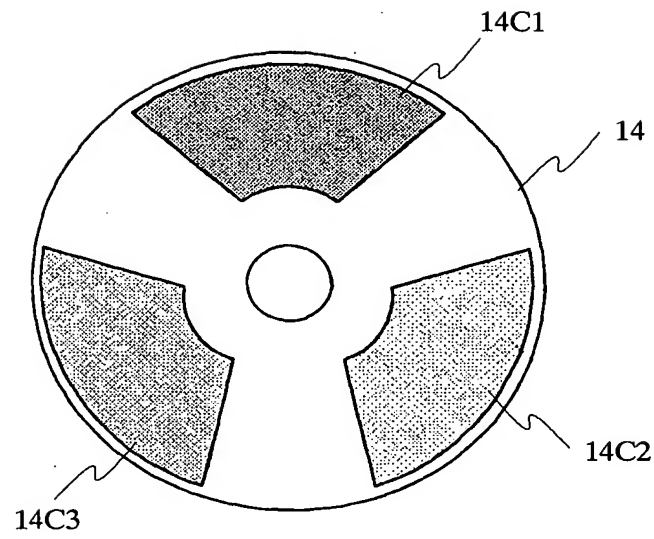

FIG.3

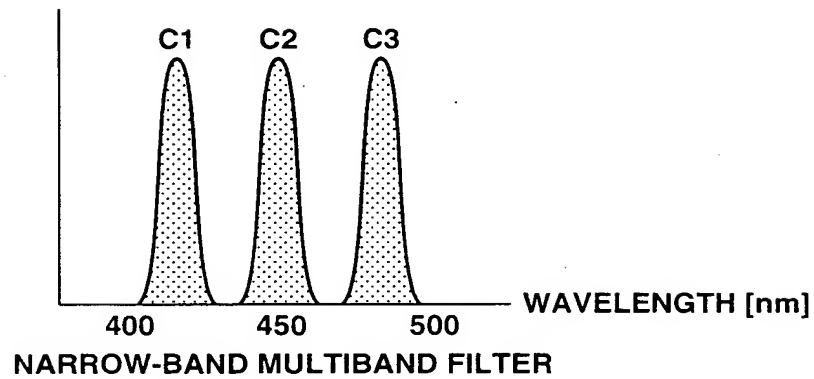

FIG.4



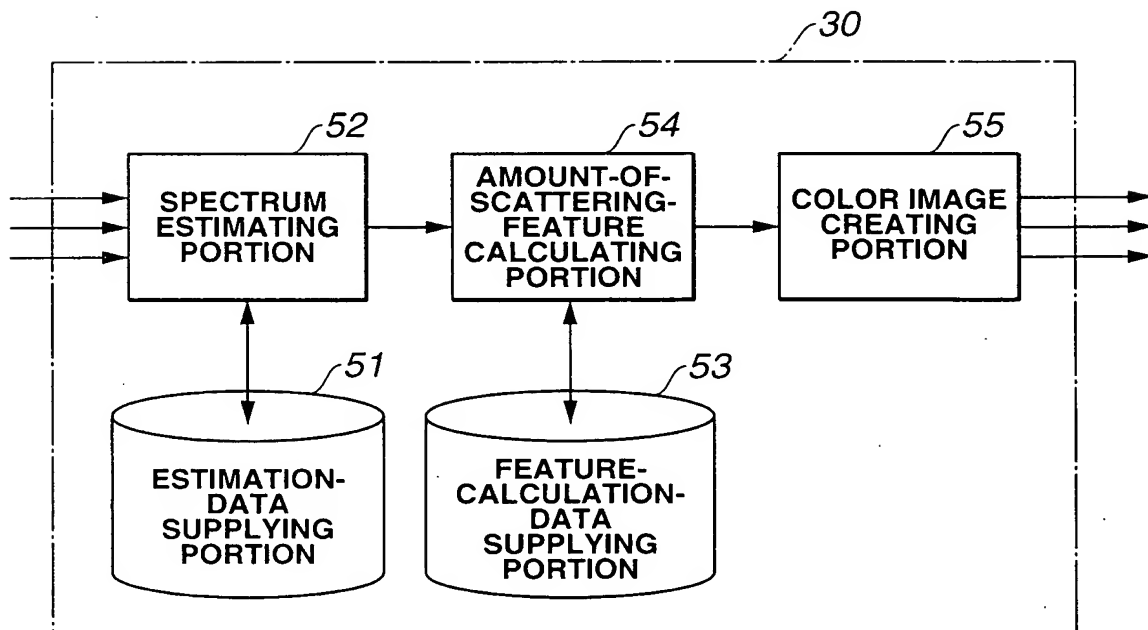

The diagram illustrates the layers of the stomach wall. From top to bottom, the layers are: Epithelium of skin, Mucous membrane layer, Mucous membrane muscle, and Inner layer of mucous membrane. A tumor is depicted as a shaded, oval-shaped mass within the epithelium of skin layer. A line points from the label 'TUMOR' to this mass. Another line points from the label 'BASAL LAYER' to the boundary between the epithelium of skin and the mucous membrane layer.

**TUMOR EMERGING FROM
BASAL LAYER**

**NORMAL MUCOUS MEMBRANE
TISSUE→ABNORMAL FORMATION→
EPITHELIAL CANCER**

FIG.7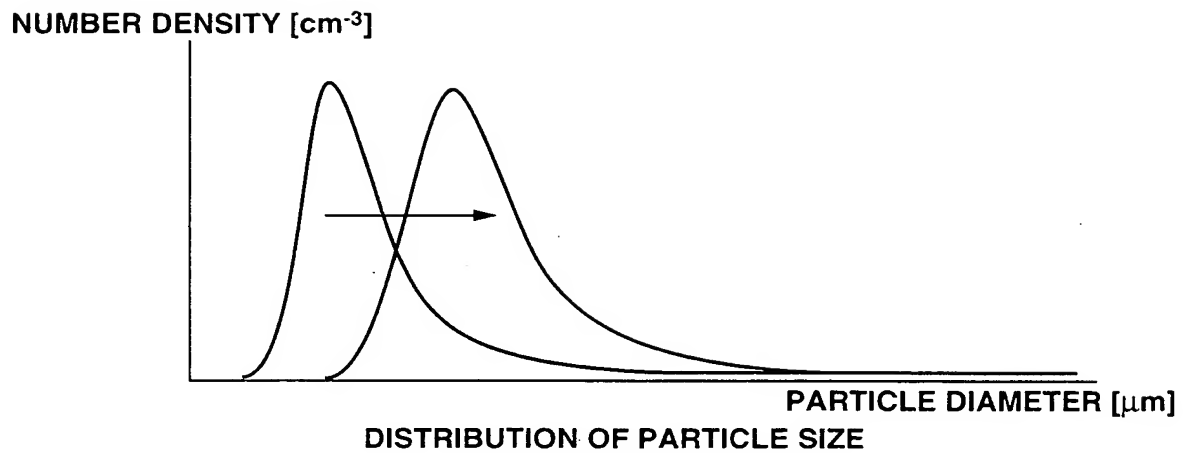 **FIG.8**

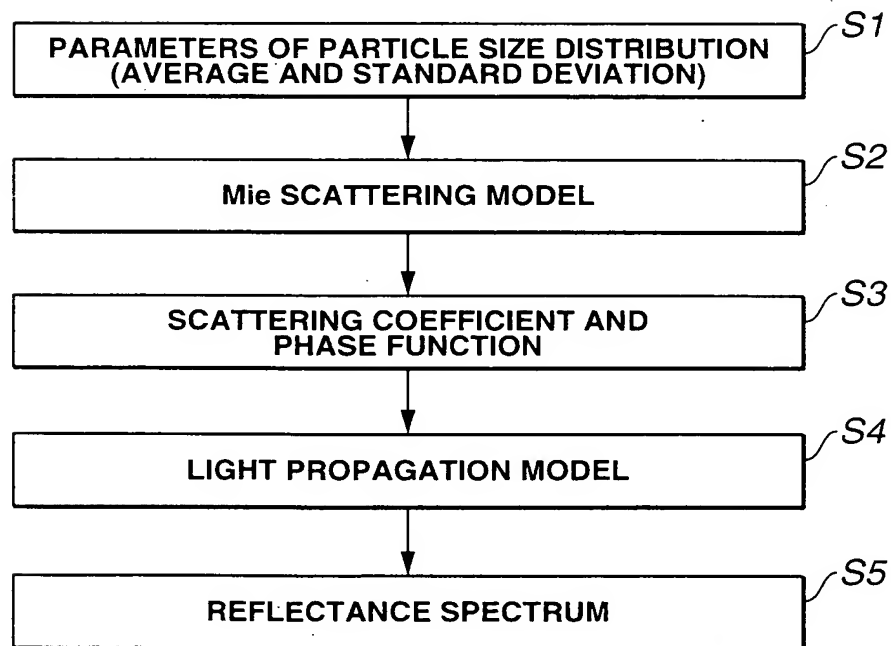

FLOW OF MODEL CALCULATION

FIG.9

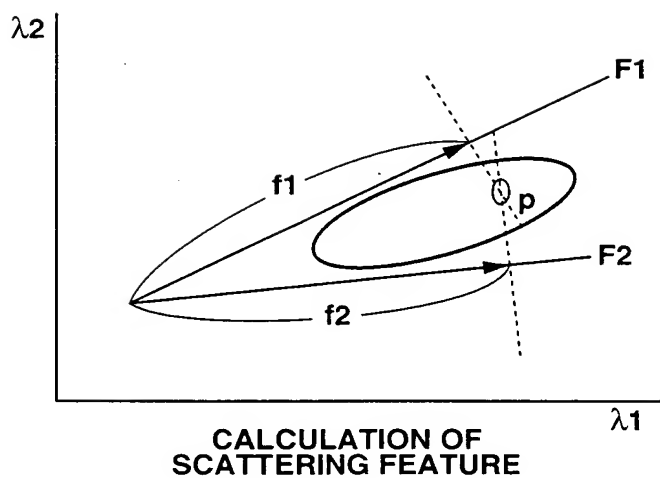

Fig.10

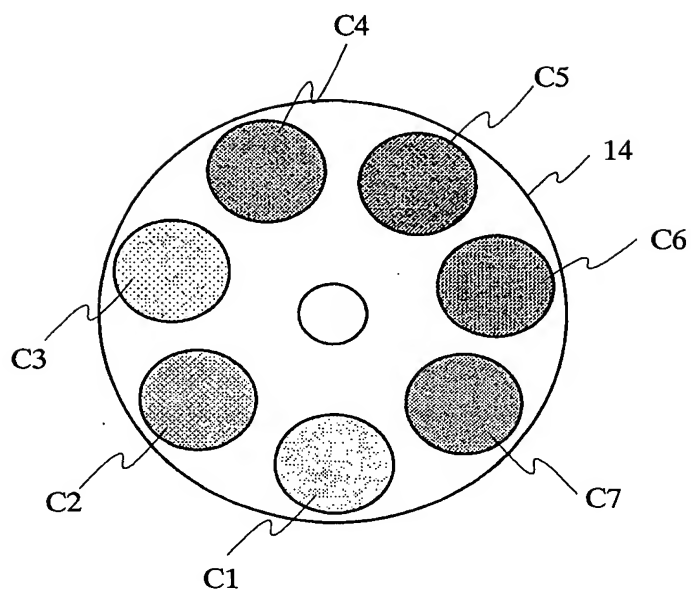

FIG.11

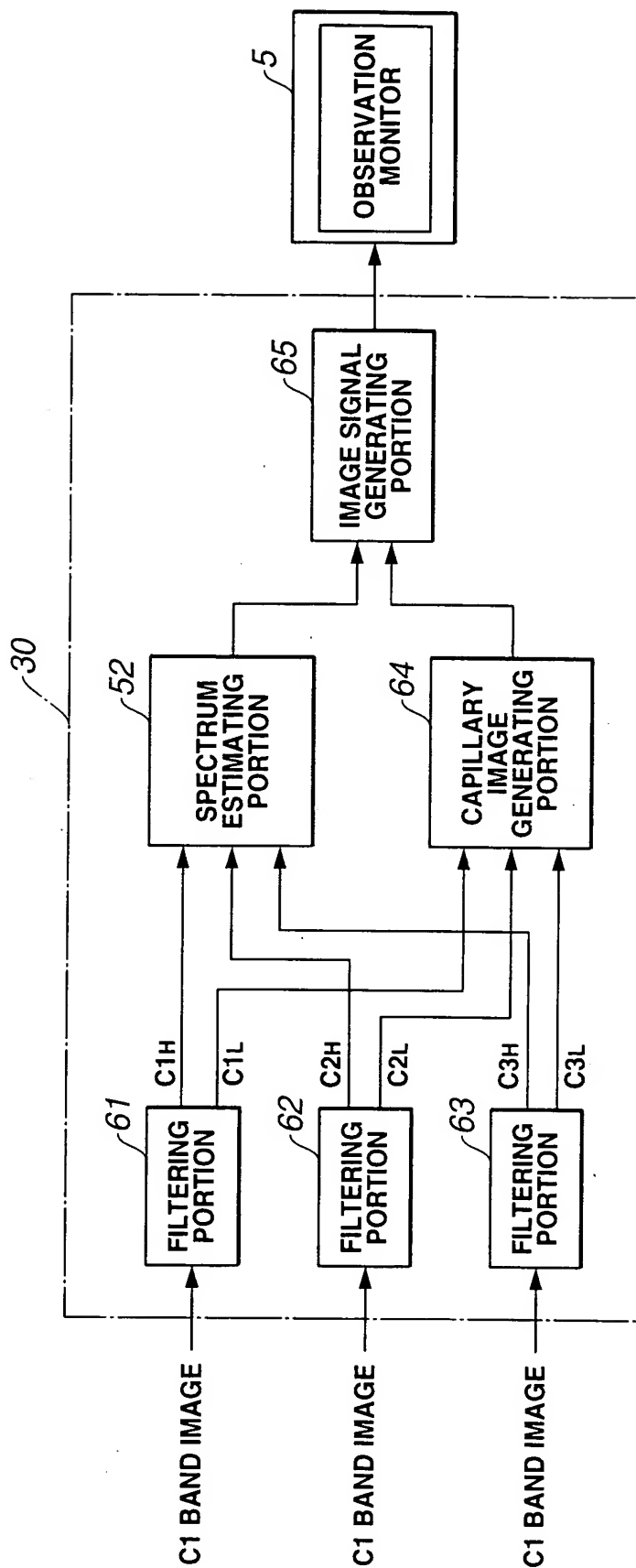

FIG.12

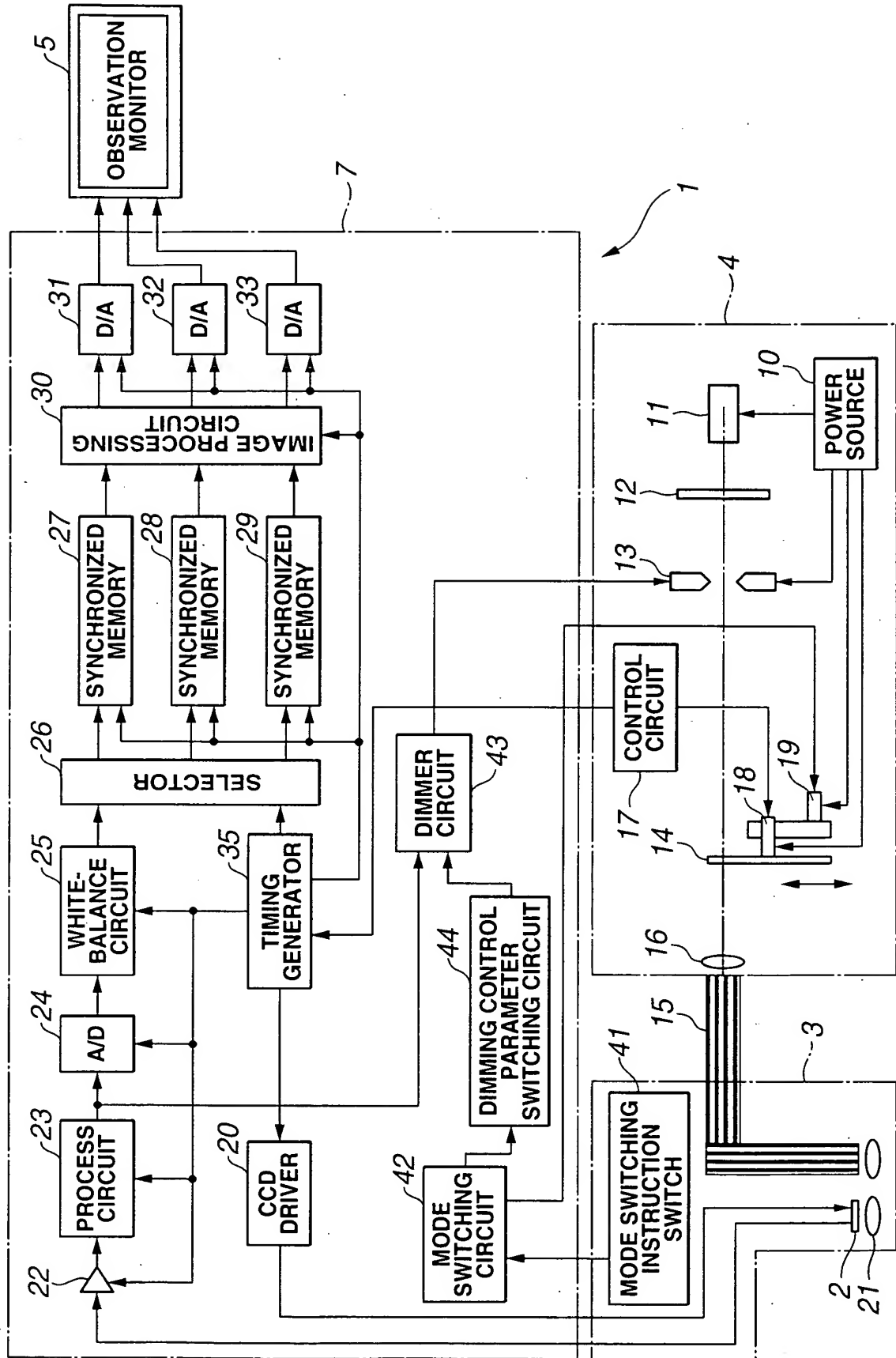

Fig.13

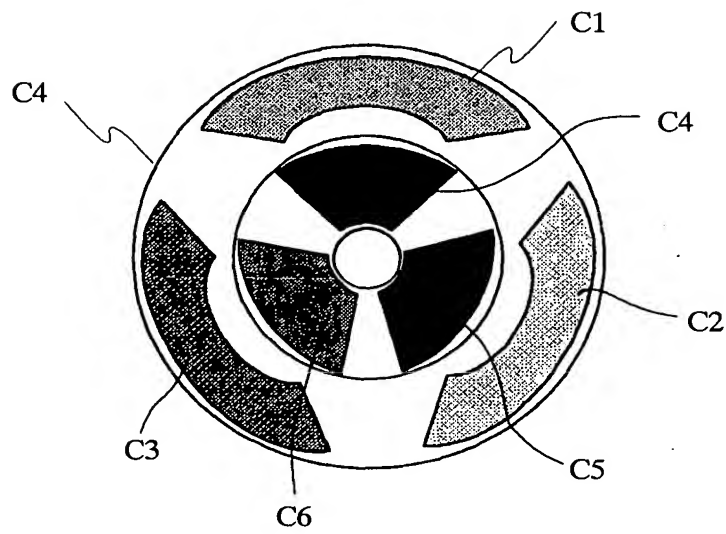

Fig.14

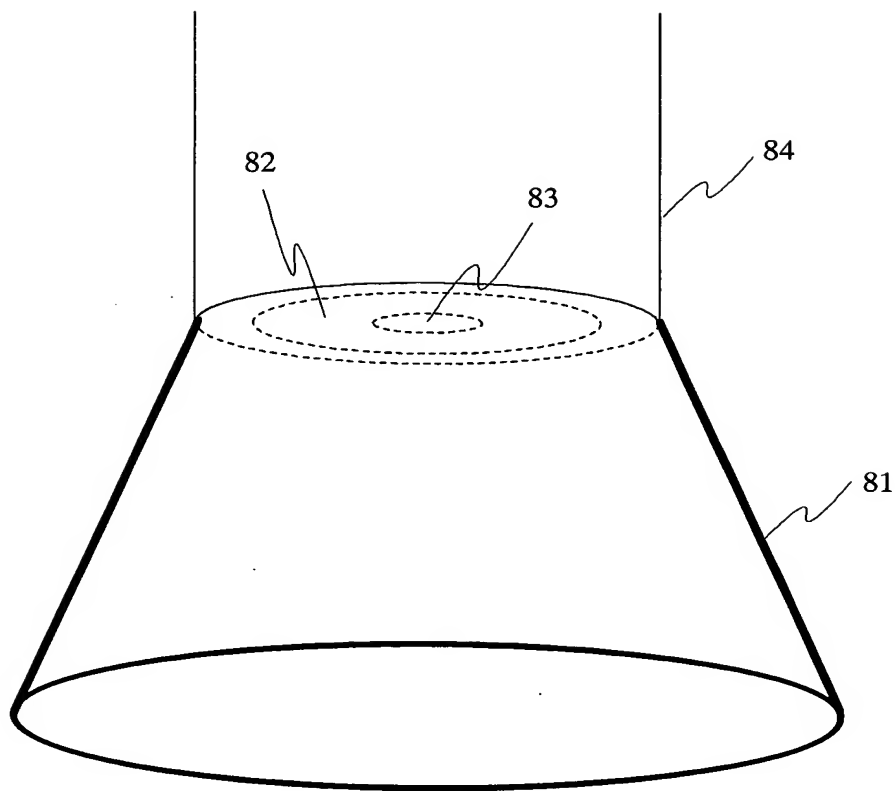

FIG.15

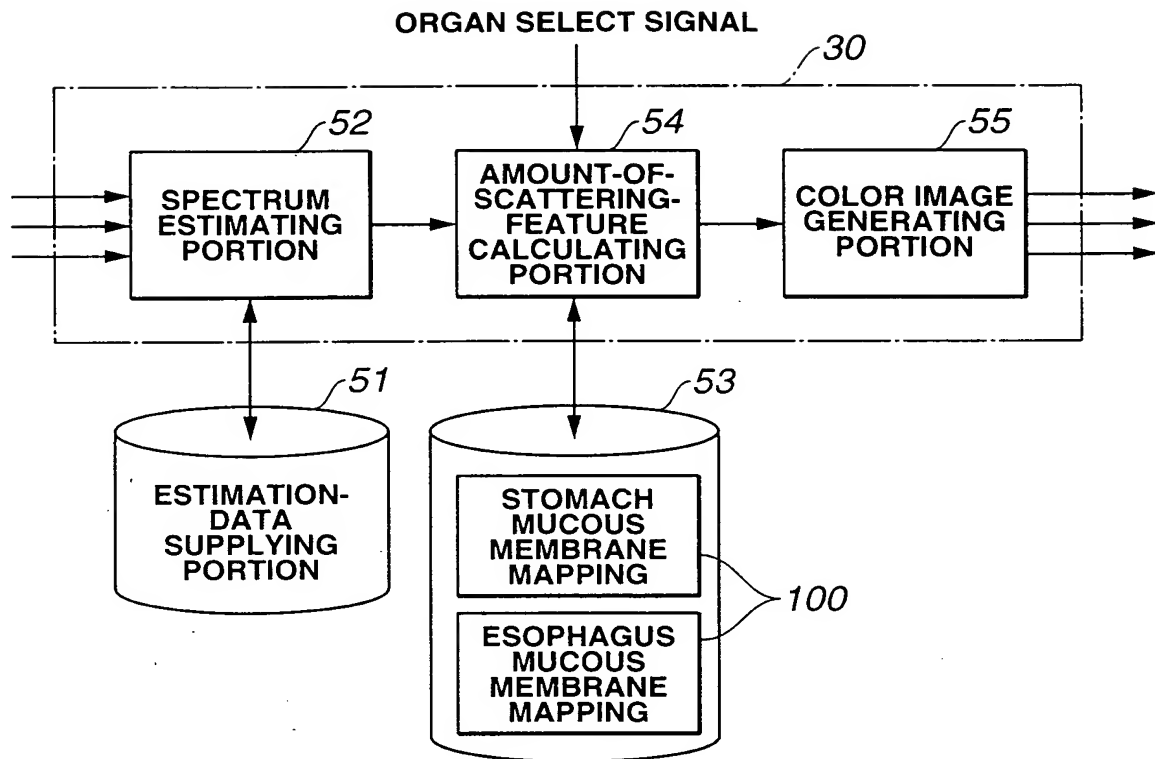

FIG.16

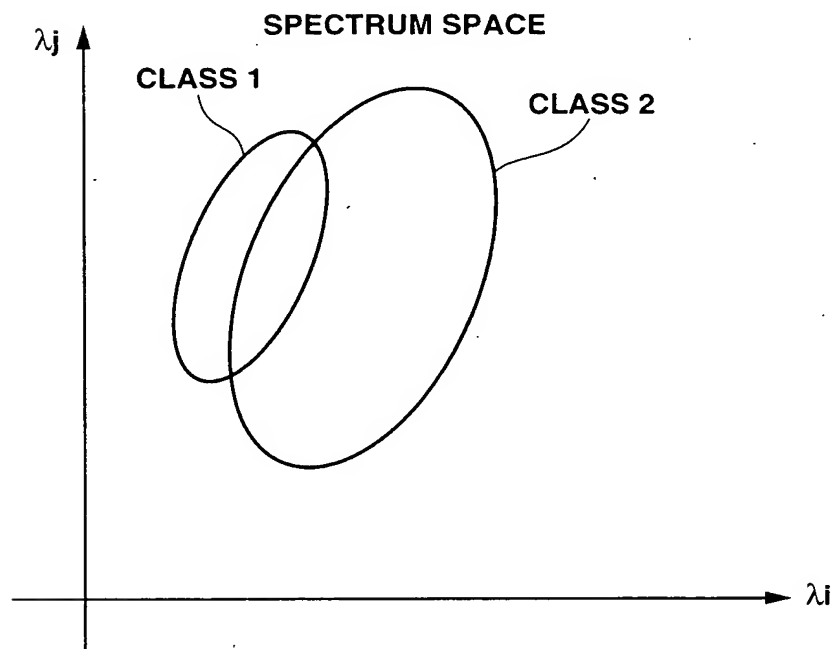

FIG.17

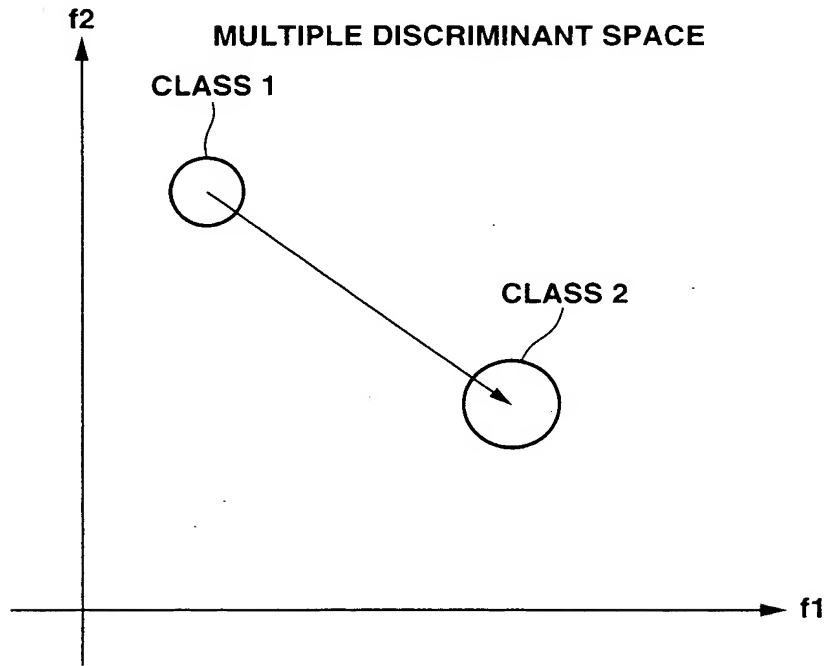

FIG.18

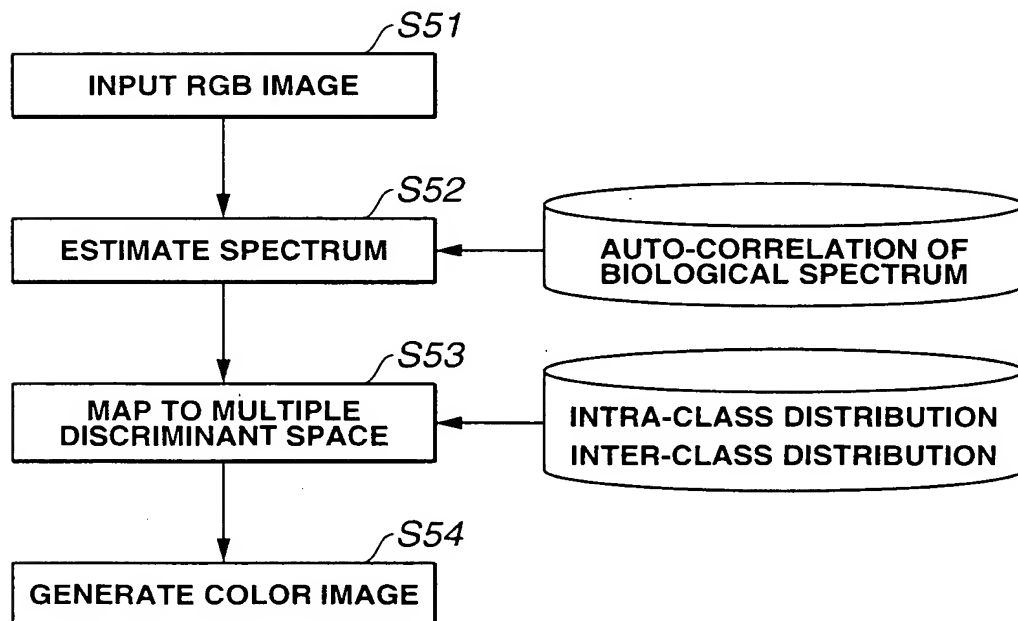

FIG.19

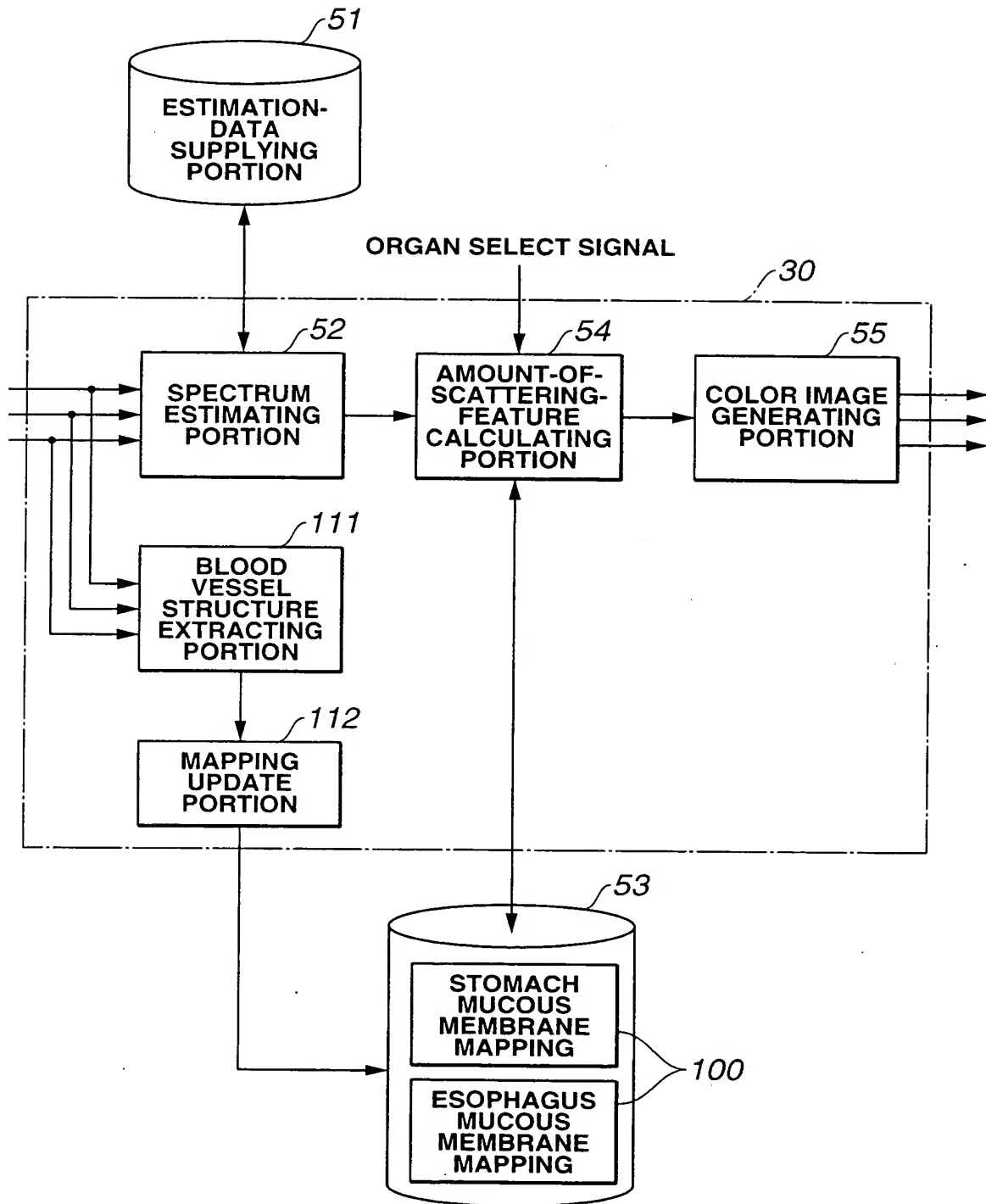

FIG.20

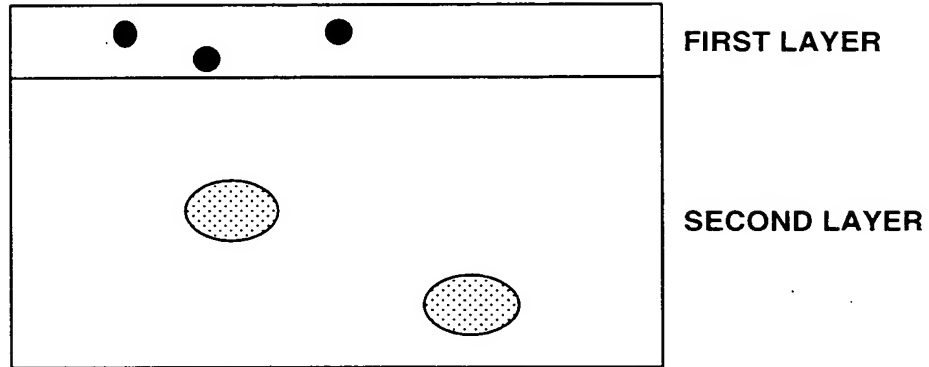

FIG.21

FIG.22

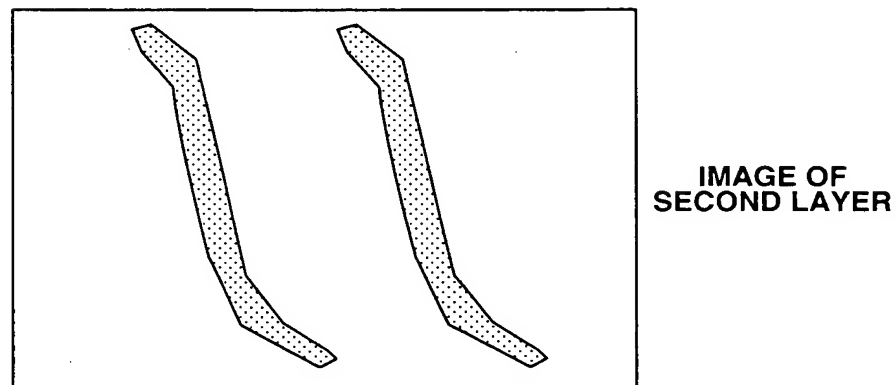

FIG.23



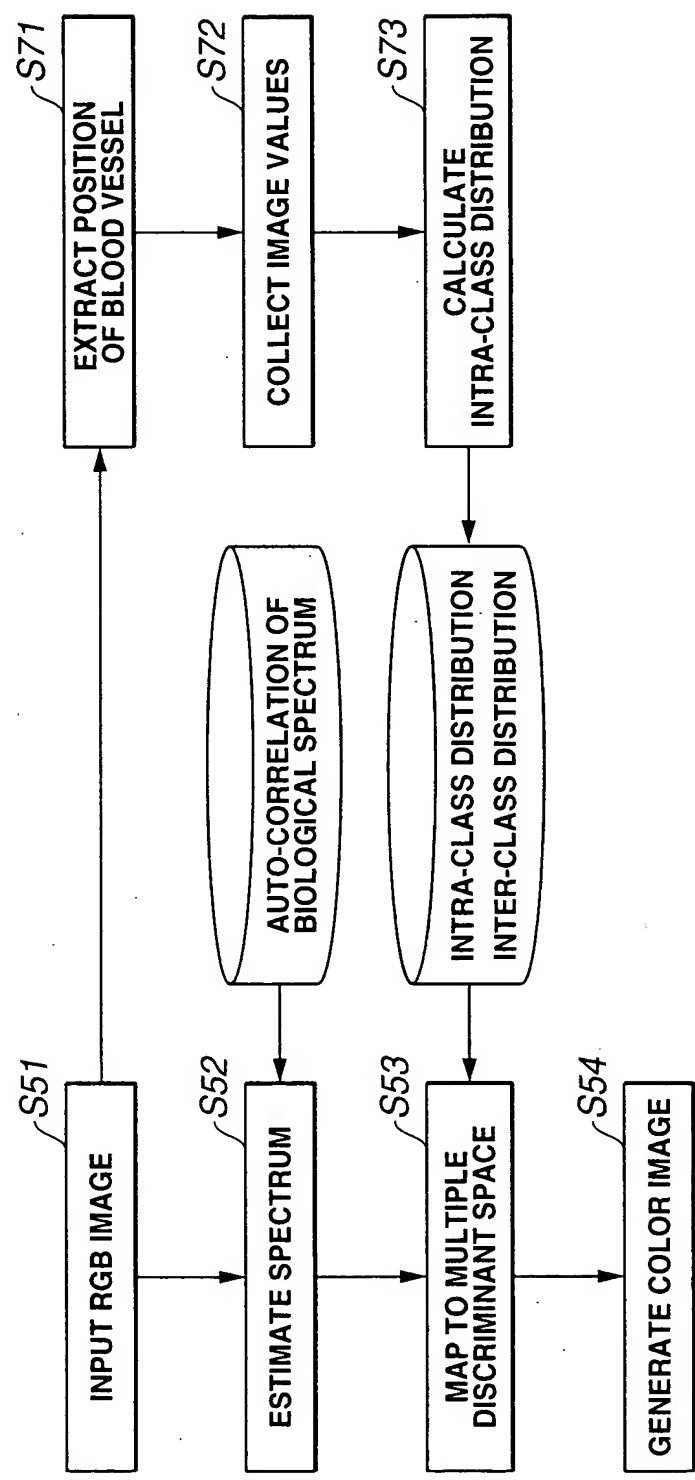

**This Page is Inserted by IFW Indexing and Scanning
Operations and is not part of the Official Record**

BEST AVAILABLE IMAGES

Defective images within this document are accurate representations of the original documents submitted by the applicant.

Defects in the images include but are not limited to the items checked:

- ☐ BLACK BORDERS
- ☐ IMAGE CUT OFF AT TOP, BOTTOM OR SIDES
- ☒ FADED TEXT OR DRAWING
- ☒ BLURRED OR ILLEGIBLE TEXT OR DRAWING
- ☐ SKEWED/SLANTED IMAGES
- ☐ COLOR OR BLACK AND WHITE PHOTOGRAPHS
- ☐ GRAY SCALE DOCUMENTS
- ☐ LINES OR MARKS ON ORIGINAL DOCUMENT
- ☐ REFERENCE(S) OR EXHIBIT(S) SUBMITTED ARE POOR QUALITY
- ☐ OTHER: _____

IMAGES ARE BEST AVAILABLE COPY.

As rescanning these documents will not correct the image problems checked, please do not report these problems to the IFW Image Problem Mailbox.